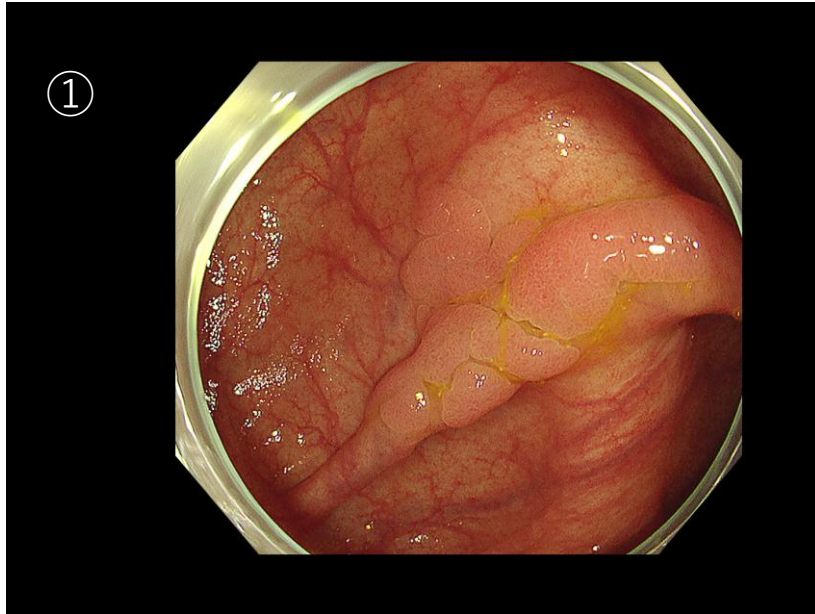
20mm以上 側方発育型腫瘍 盲腸病変



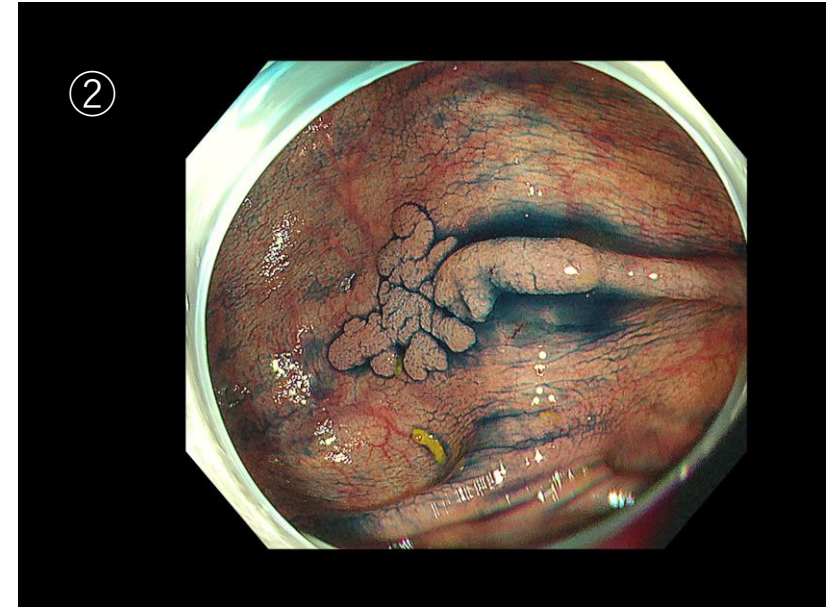

色素観察による病変全体像の把握



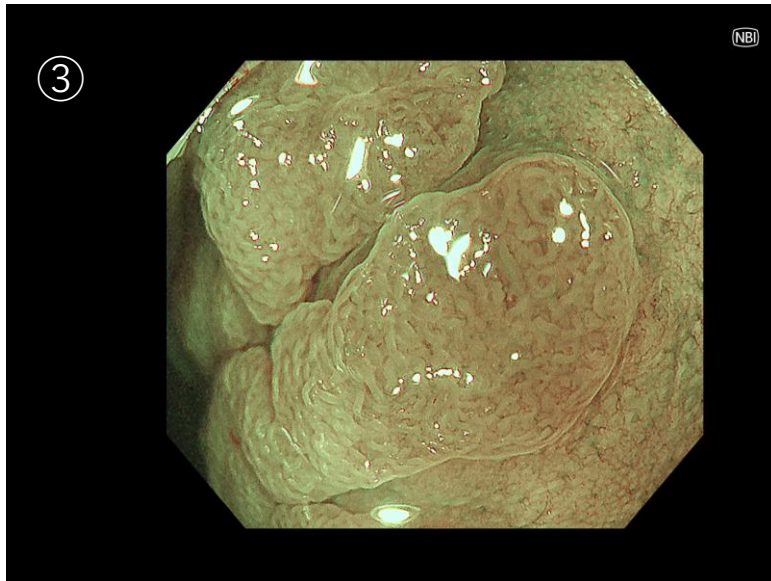

拡大観察による性状の詳細な観察



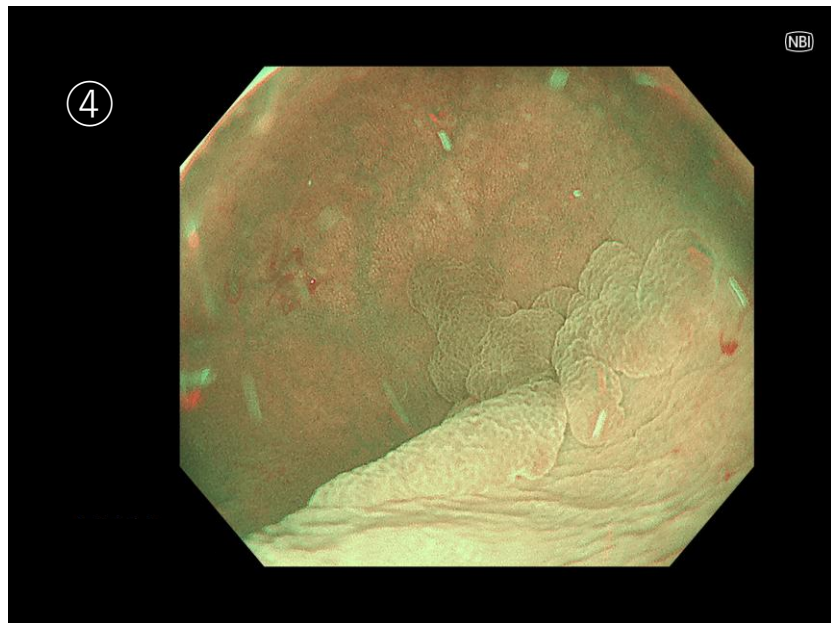

管腔内を水で満たす(浸水)



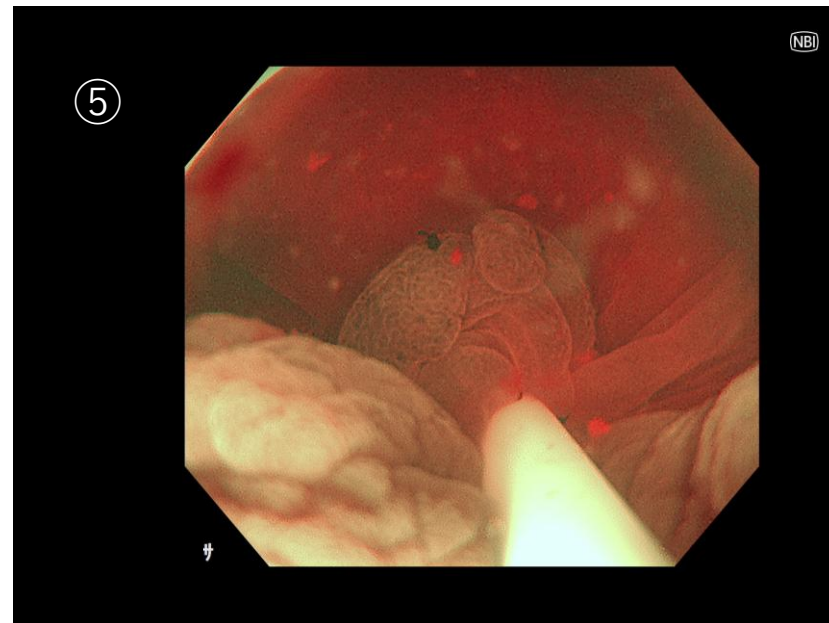

病変を浮き上がらせてスネアで絞扼



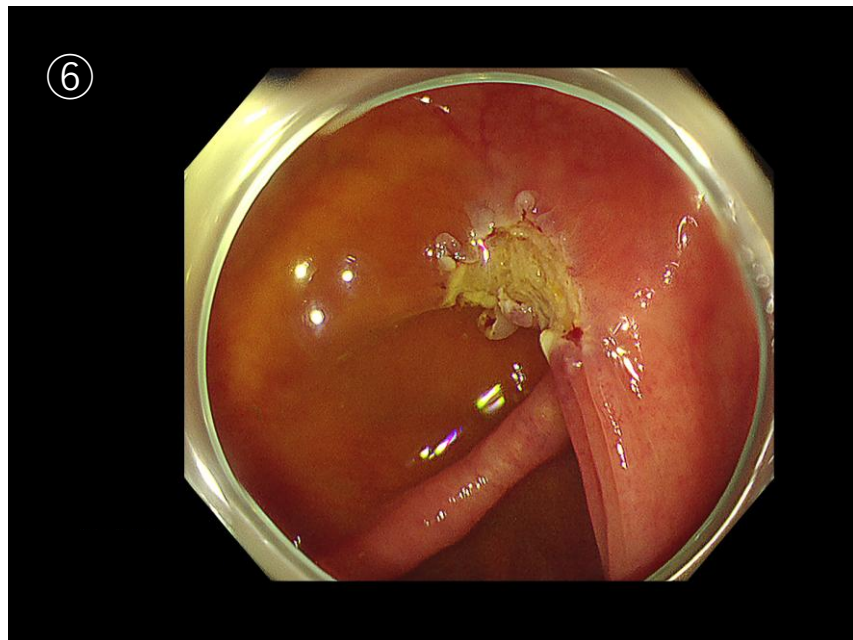

腫瘍切除後



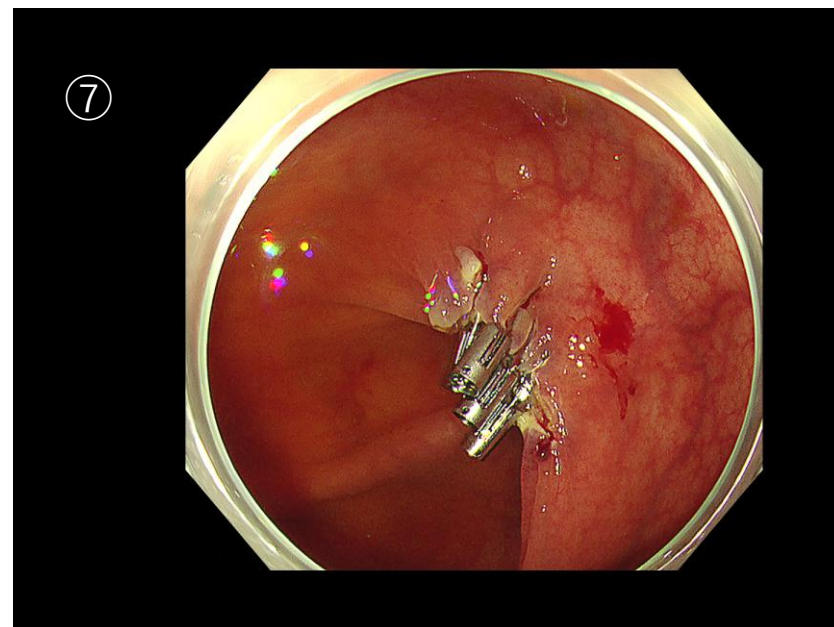

出血予防にクリップで縫縮して終了